

CASE REPORT

Open Access



Klippel–Trenaunay–Weber syndrome with atypical presentation of hypersplenism and nephrotic syndrome: a case report

Linda Kundzina^{1*} and Sandra Lejniece^{2,3}

Abstract

Background: Klippel–Trenaunay–Weber syndrome is a rare syndrome; unfortunately, very few studies of the connection between hypersplenism, nephrotic syndrome, and Klippel–Trenaunay–Weber syndrome have been published.

Case presentation: We report the case of a 40-year-old white man with a typical clinical presentation of Klippel–Trenaunay–Weber syndrome, including “port-wine stains,” varicose veins, hypertrophy of lower extremities, and arteriovenous fistula, as well as an unfortunate development of hypersplenism and nephrotic syndrome.

Conclusions: This case report described considerable atypical relevance of Klippel–Trenaunay–Weber syndrome and hypersplenism together with nephrotic syndrome. A multidisciplinary approach was made. Unfortunately, hypersplenism is characterized by pancytopenia that suggests splenectomy, whereas nephrotic syndrome is an indication for renal biopsy; the splenectomy and renal biopsy were delayed due to our patient’s severe condition. Deeper analysis including study of other patients with Klippel–Trenaunay–Weber syndrome would help us to understand the connection between elevated spleen and liver sizes, nephrotic syndrome, and Klippel–Trenaunay–Weber syndrome.

Keywords: Klippel–Trenaunay–Weber syndrome, Hypersplenism, Nephrotic syndrome

Background

Klippel–Trenaunay–Weber syndrome (KTWS), defined as a sporadic disorder, is characterized by “port-wine stains,” lymphatic anomalies, and varicose veins in association with variable overgrowth of soft tissue and bone that is present at birth together with arteriovenous malformations [1–3]. The diagnosis of KTWS is based on physical signs and symptoms, as well as genetic testing; computed tomography (CT), magnetic resonance imaging (MRI), and Doppler studies may be useful in determining the extent of the condition and the best way for managing it [2–5]. Very few studies of a connection between hypersplenism, nephrotic syndrome, and KTWS have been published.

Case presentation

A 40-year-old white man with a disease history of KTWS diagnosed since birth presented with iron deficiency anemia, his hemoglobin (Hb) level was 9 g/dL, and complaints about episodes of hematuria and weakness. The remarkable findings of a physical examination were port-wine stains and varicose veins on his limbs and part of his torso (Figs. 1, 2, and 3), and hypertrophy of both lower extremities: status after amputation of the digits of his left foot and soft tissue resection of plantar surface with auto-skin plastic; and arteriovenous fistula in both legs. MRI and Doppler studies showed: splenomegaly (size 20 × 12 cm) since 1998; multiple hemangiomas in spleen, liver, and bladder; hepatomegaly since 2009 (Figs. 4, 5 and 6); and varicose mesenteric veins. A CT scan in 1998 revealed phleboliths in his pelvis around his colon and bladder. Dynamic renal scintigraphy in 2016 showed slowed

* Correspondence: linda.kundzina@gmail.com

¹Faculty of Medicine, Riga Stradins University, Riga, Latvia

Full list of author information is available at the end of the article



© The Author(s). 2017 **Open Access** This article is distributed under the terms of the Creative Commons Attribution 4.0 International License (<http://creativecommons.org/licenses/by/4.0/>), which permits unrestricted use, distribution, and reproduction in any medium, provided you give appropriate credit to the original author(s) and the source, provide a link to the Creative Commons license, and indicate if changes were made. The Creative Commons Public Domain Dedication waiver (<http://creativecommons.org/publicdomain/zero/1.0/>) applies to the data made available in this article, unless otherwise stated.



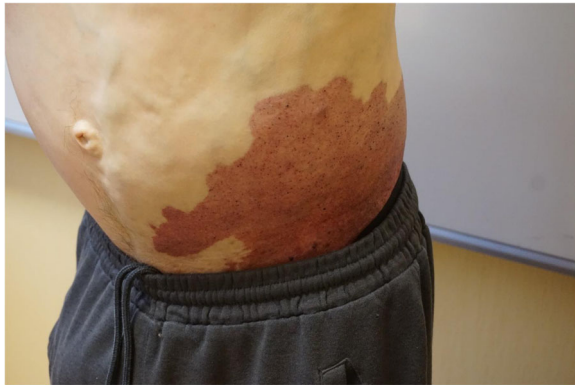

Fig. 1 Port-wine stains



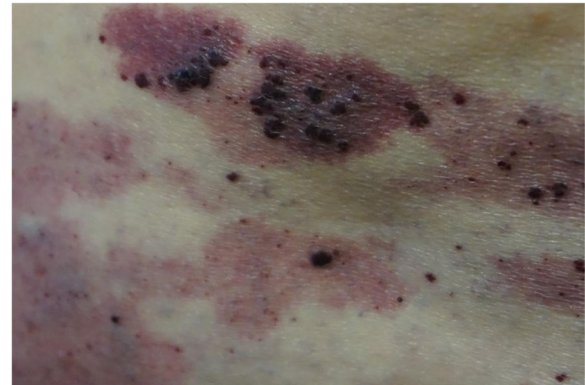

Fig. 3 Port-wine stains

excretion due to minor disorder of vascularization of both kidneys with weakened renal function. Laboratory results displayed pancytopenia consisting of normochromic normocytic anemia (Hb, 9 g/dL), neutropenia ($1.24 \times 10^3/\mu\text{L}$) and thrombocytopenia ($107 \times 10^3/\mu\text{L}$). Biochemical tests revealed low 25-hydroxyvitamin D (10.67, normal range 30 to 100 ng/ml), fibrinogen (1.1, normal range 1.8 to 3.6 g/l), calcium (1.95, normal range 2.08 to 2.65 mmol/l), and normal creatinine and parathyroid hormone (PTH) level. Hypoalbuminemia (27, normal range 35 to 52 g/l), hyperlipidemia (2.31, normal range < 1.7 mmol/l), and proteinuria (6.85 g/L) described the main criteria for nephrotic syndrome. During hospitalization he received multiple transfusions of red blood cells, perindopril, amlodipine, atorvastatin, allopurinol, and Vigantoel (vitamin D₃).

Discussion

This case showed a typical presentation of KTWS, including signs like port-wine stains, varicose veins, hypertrophy of low extremities, and arteriovenous

fistula. However, an unusual presentation of KTWS was also displayed: KTWS and nephrotic syndrome combined with hypersplenism, which was probably caused by numerous hemangiomas found in his spleen and liver. Splenectomy was suggested due to multiple transfusions of red blood cells, which were prescribed during his hospitalization and did not lead to long-term improvement. A renal biopsy, which is performed to verify cause of nephrotic syndrome, was delayed due to his severe condition. The connection between KTWS, hypersplenism, and nephrotic syndrome is still unclear due to the rare presentation of KTWS itself. A renal biopsy could help to identify the cause of nephrotic syndrome, leading to a better



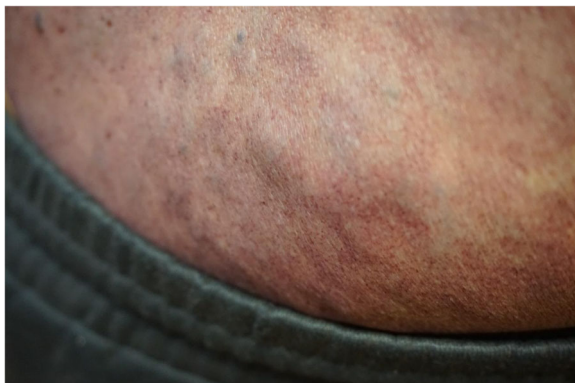

Fig. 2 Port-wine stains



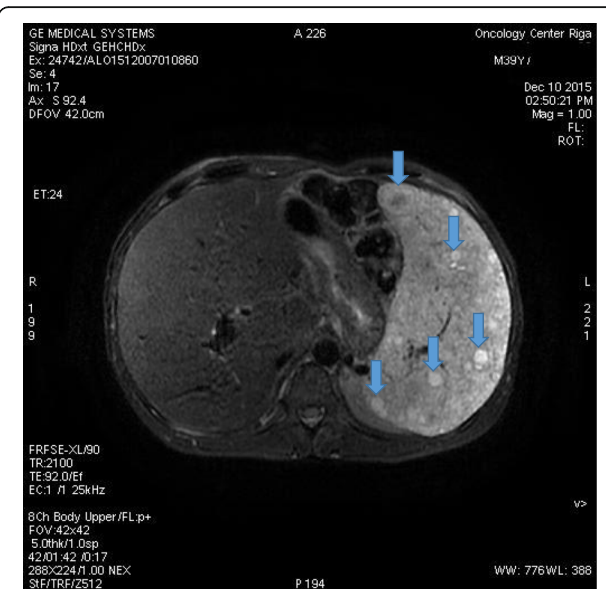

Fig. 4 Magnetic resonance imaging (MRI) showing hepatosplenomegaly with multiple hemangiomas in spleen (arrows)

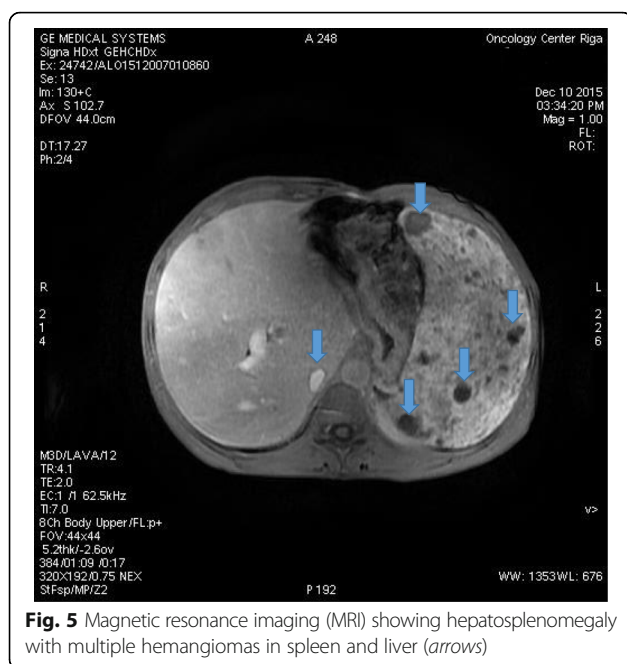

Fig. 5 Magnetic resonance imaging (MRI) showing hepatosplenomegaly with multiple hemangiomas in spleen and liver (arrows)

comprehension of the unclear connection between KTWS, hypersplenism, and nephrotic syndrome.

Conclusions

Signs like port-wine stains, varicose veins, hypertrophy of lower extremities, and arteriovenous fistula are typical of KTWS. This case showed considerable atypical relevance: KTWS and hypersplenism together with

nephrotic syndrome. Unfortunately, hypersplenism is characterized by pancytopenia that suggests splenectomy, whereas nephrotic syndrome is an indication for renal biopsy; the splenectomy and renal biopsy were delayed due to our patient's severe condition. Deeper analysis including study of other patients with KTWS would help us to understand the connection between elevated spleen and liver sizes, nephrotic syndrome, and KTWS.

Acknowledgements

None.

Funding

None.

Availability of data and materials

Yes.

Authors' contributions

LK: data collection, writing of the manuscript, and correction of the manuscript. SL: data collection, writing of the manuscript, and correction of the manuscript. Both authors read and approved the final manuscript.

Ethics approval and consent to participate

Yes. Riga Stradiņš University Ethical Committee.

Consent for publication

Written informed consent was obtained from the patient for publication of this case report and any accompanying images. A copy of the written consent is available for review by the Editor-in-Chief of this journal.

Competing interests

The authors declare that they have no competing interests.

Publisher's Note

Springer Nature remains neutral with regard to jurisdictional claims in published maps and institutional affiliations.

Author details

¹Faculty of Medicine, Riga Stradiņš University, Riga, Latvia. ²Department of Internal Diseases, Riga Stradiņš University, Riga, Latvia. ³Riga East Clinical University Hospital, Chemotherapy and Hematology Clinic, Riga, Latvia.

Received: 4 July 2017 Accepted: 2 August 2017

Published online: 21 August 2017

References

1. Oduber CE, van der Horst CM, Hennekam RC. Klippel-Trenaunay syndrome: diagnostic criteria and hypothesis on etiology. *Ann Plast Surg.* 2008;60:217–23.
2. Sung HM, Chung HY, Lee SJ, Lee JM, Huh S, Lee JW, *et al.* Clinical Experience of the Klippel-Trenaunay Syndrome. *Arch Plast Surg.* 2015;42(5):552–8.
3. Cohen Jr MM. Klippel-Trenaunay syndrome. *Am J Med Genet.* 2000;93(3):171–5.
4. Husmann DA, Rathburn SR, Driscoll DJ. Klippel-Trenaunay syndrome: incidence and treatment of genitourinary sequelae. *J Urol.* 2007;177(4):1244–9.
5. Hu Y, Li L, Seidelmann SB, *et al.* Identification of association of common *AGGF1* variants with susceptibility for Klippel-Trenaunay syndrome using the structure association program. *Ann Hum Genet.* 2008;72:636–43.

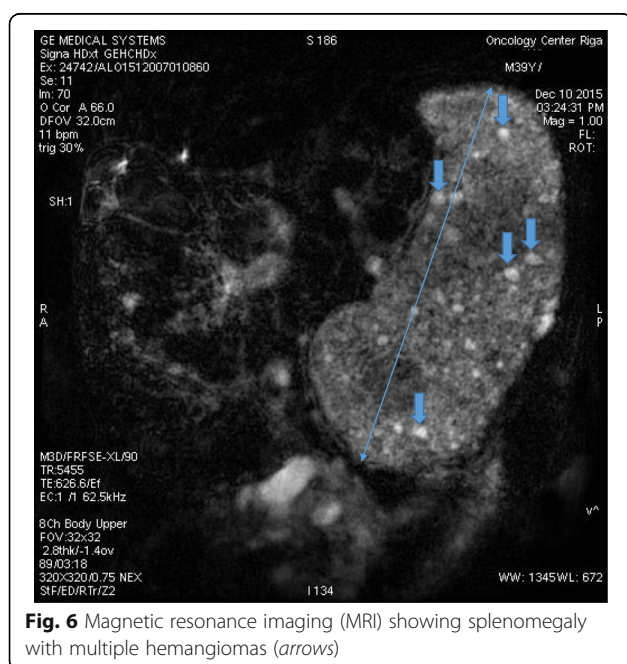

Fig. 6 Magnetic resonance imaging (MRI) showing splenomegaly with multiple hemangiomas (arrows)